

Fig. 1

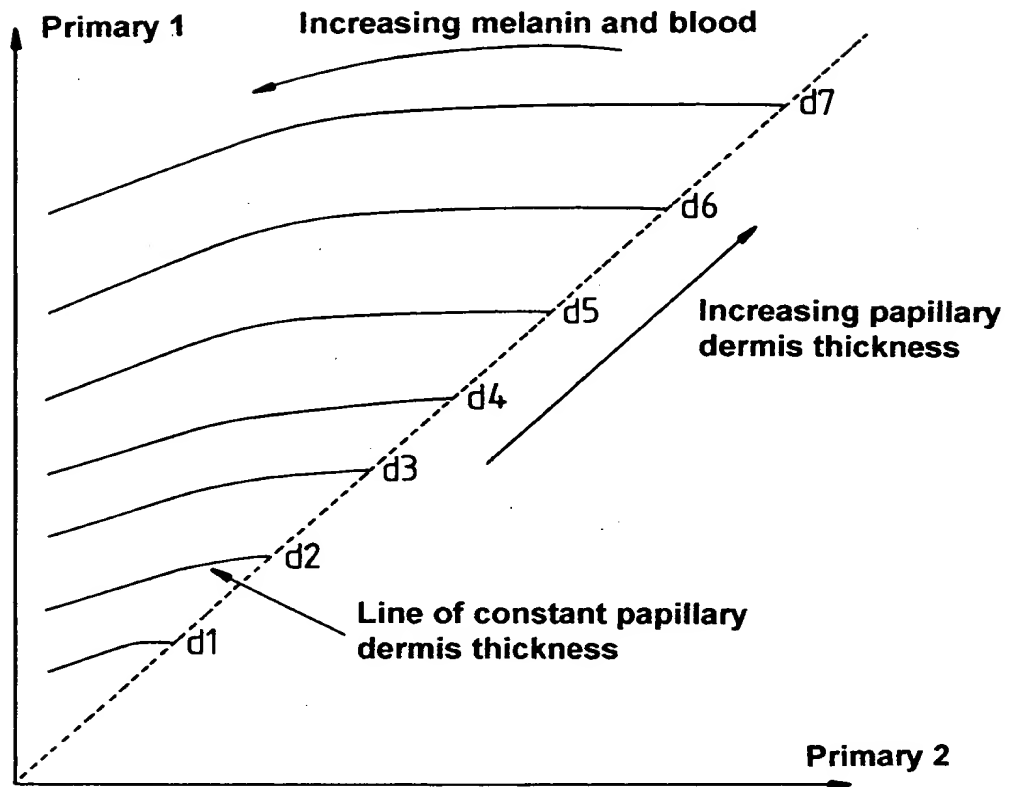

Fig. 2



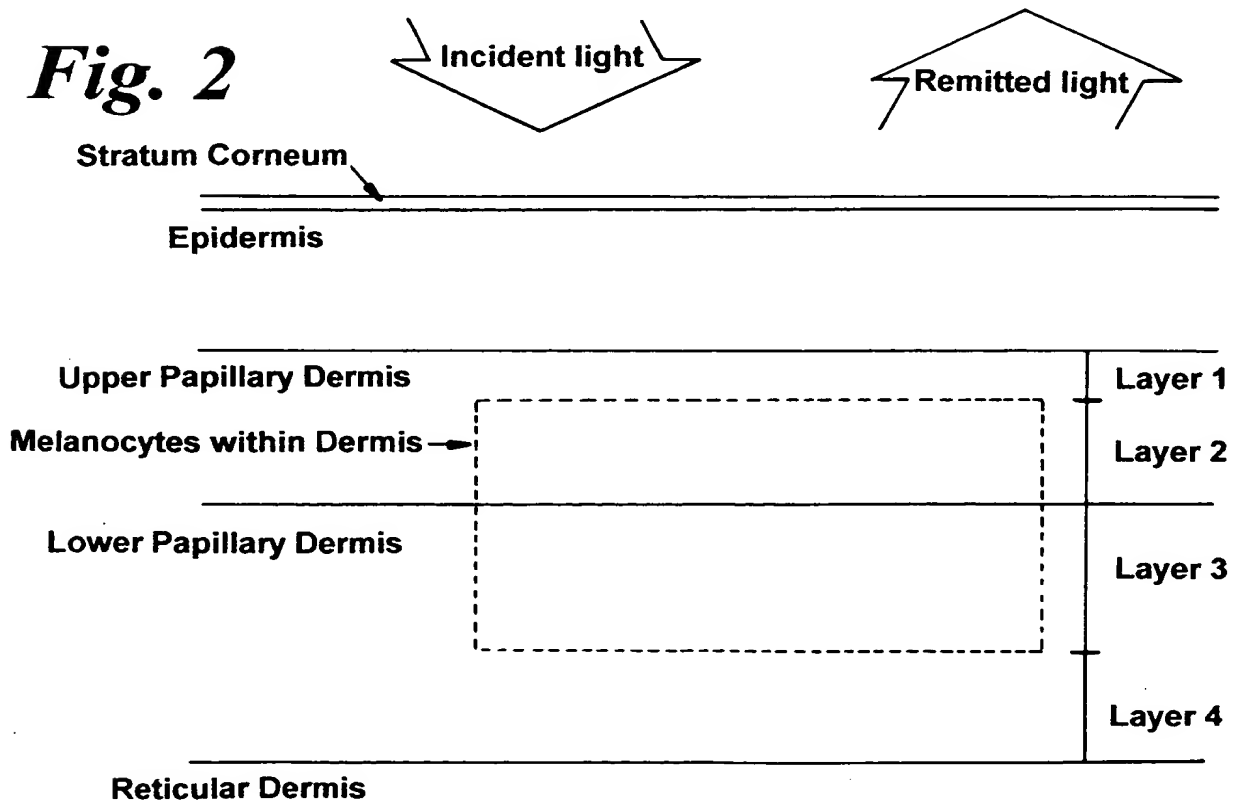

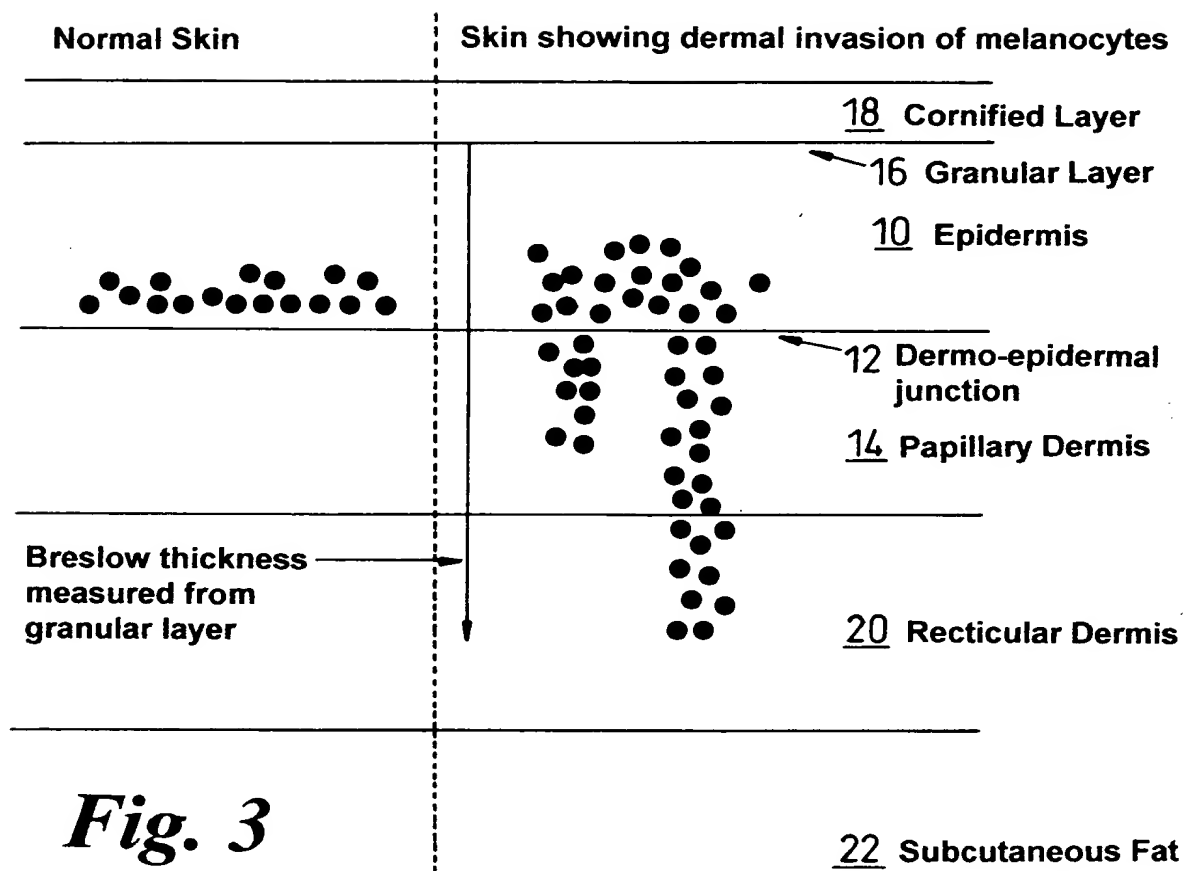

Fig. 3

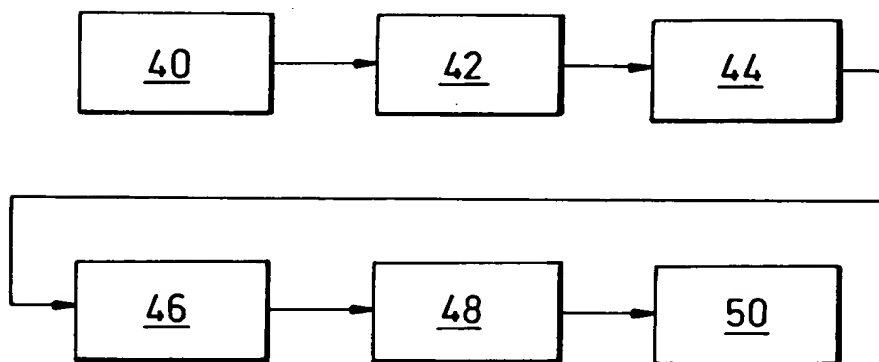

Fig. 4

Fig. 5

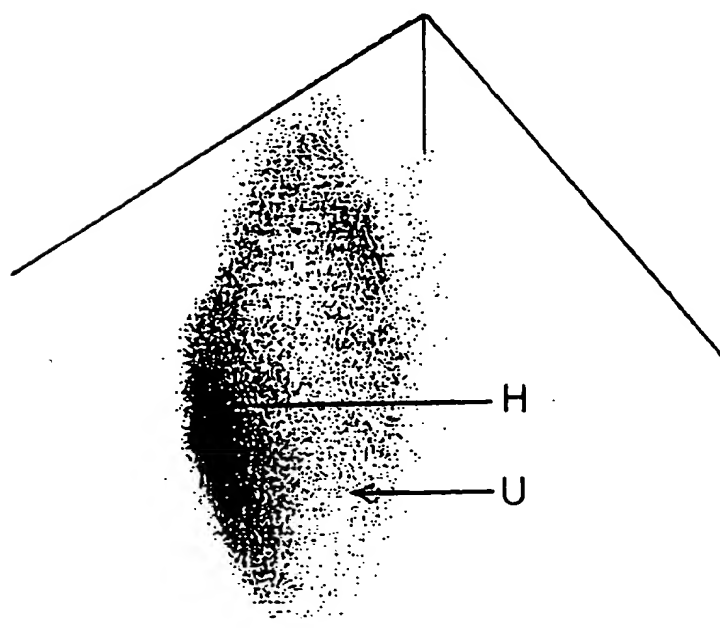

Fig. 6

00760387-011294



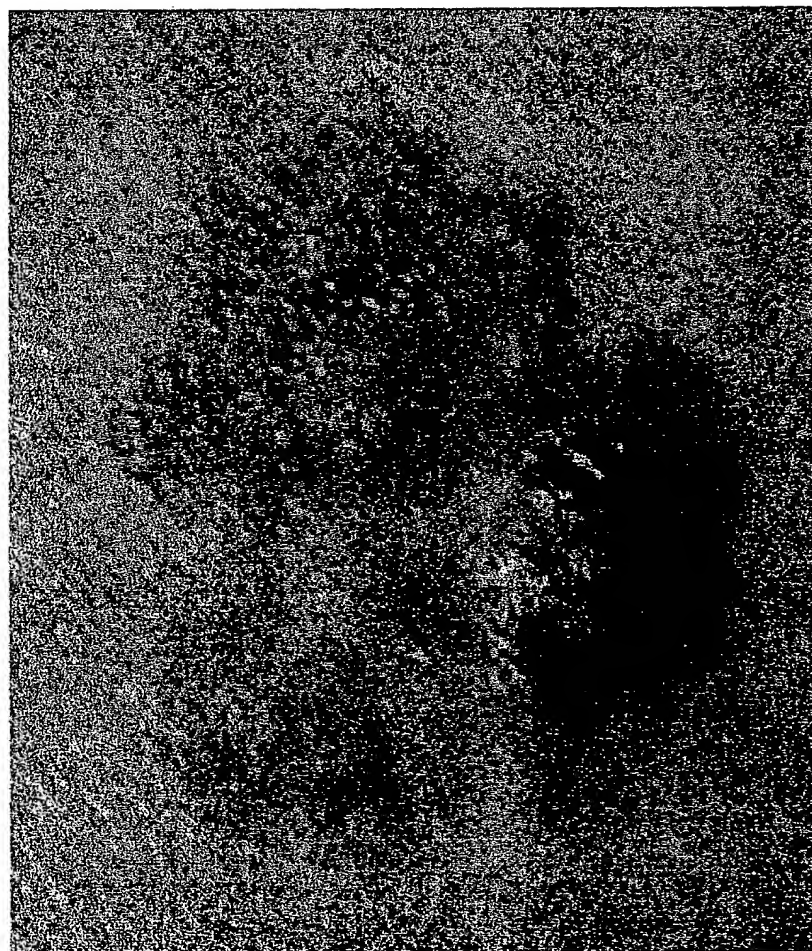

Fig. 7

Epidermis

Rete pegs

Dermal papillae

Papillary dermis

Reticular dermis

V_1 V_2 V_3

max1

min1

C1

Fig. 8

Fig. 16

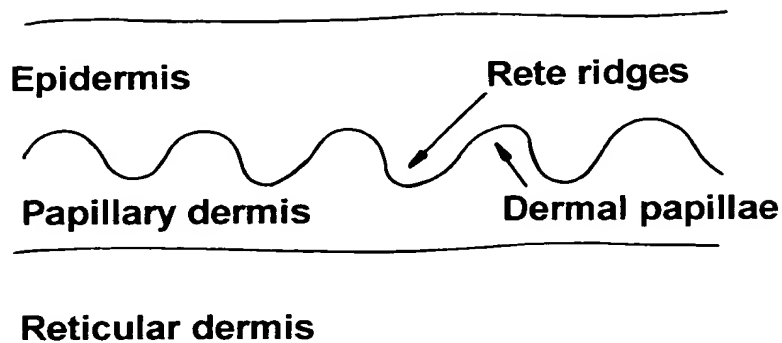

Fig. 9

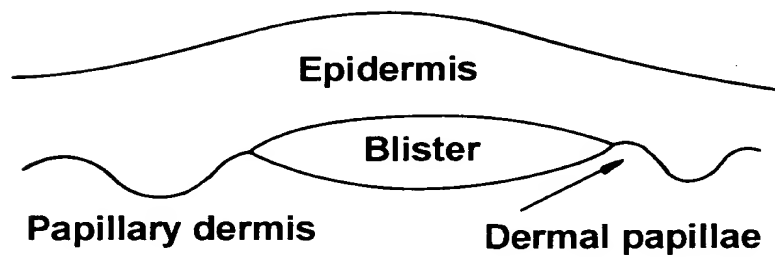

Fig. 10

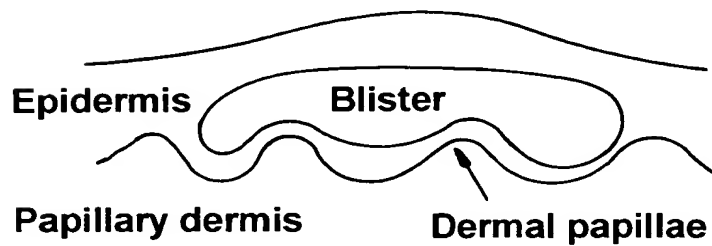

Fig. 11

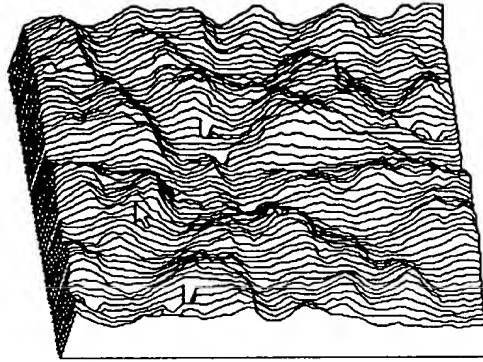

Fig. 12

Fig. 13

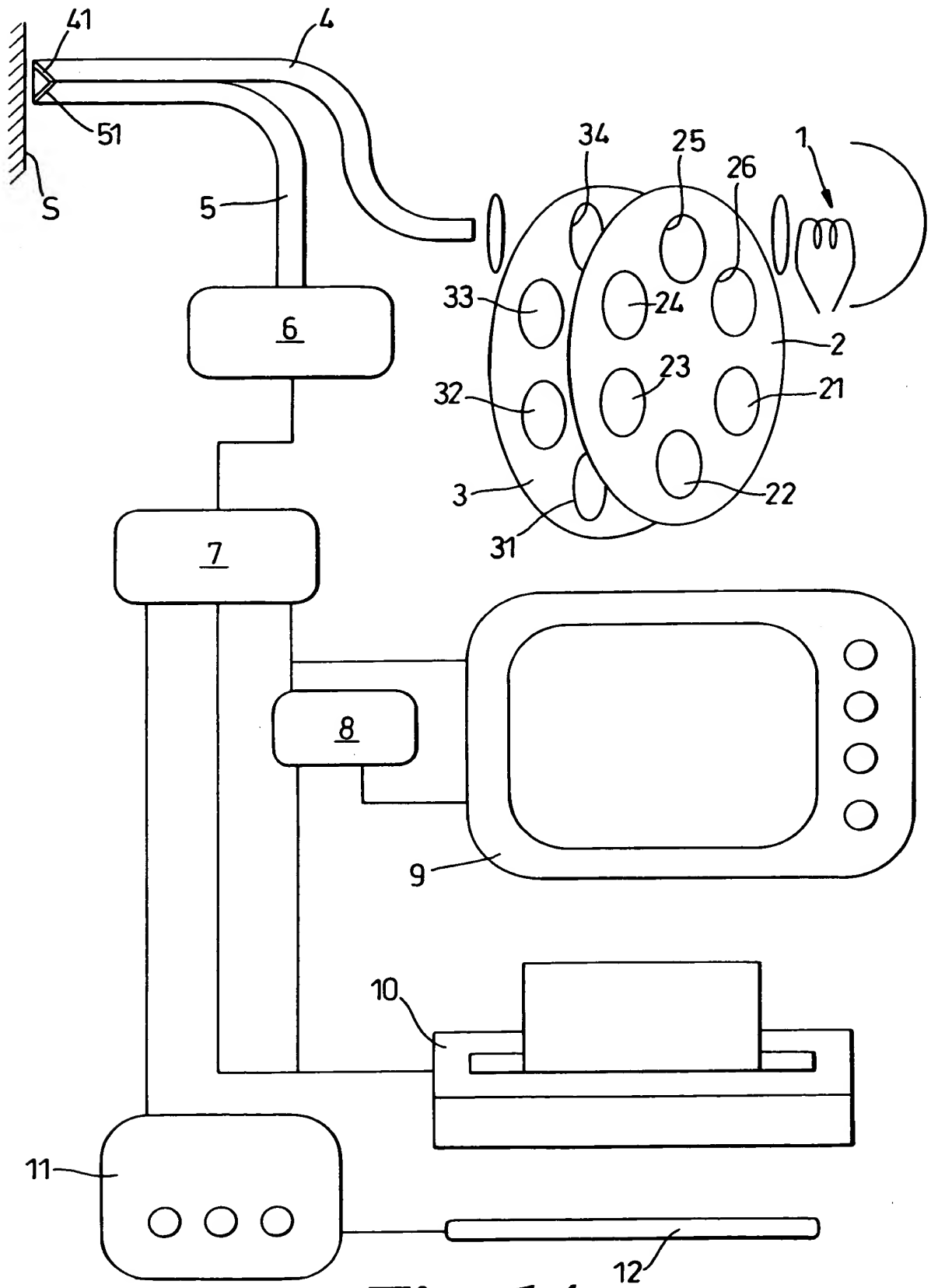

Fig. 14

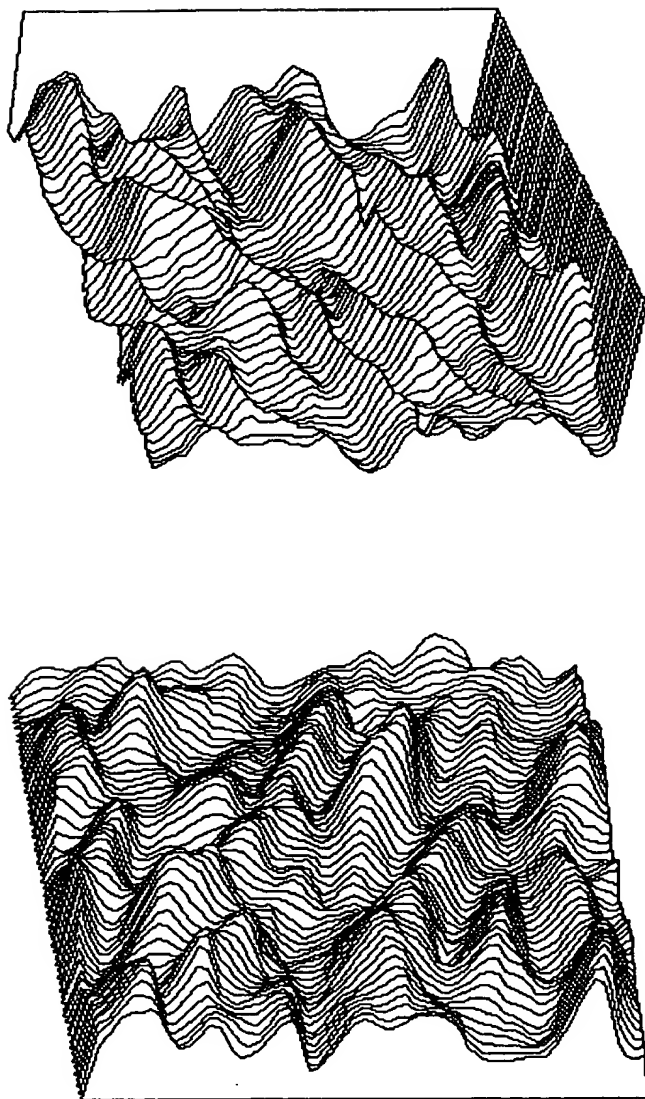

Fig. 15